High-dose rifampin improves bactericidal activity without increased intracerebral inflammation in animal models of tuberculous meningitis

Camilo A. Ruiz-Bedoya,^{1,2,3} Filipa Mota,^{1,2,3} Elizabeth W. Tucker,^{1,2,4} Farina J. Mahmud,^{1,2,3} Maria I. Reyes-Mantilla,⁵ Clara Erice,^{1,2,4} Melissa Bahr,^{1,2,3} Kelly Flavahan,^{1,2,3} Patricia de Jesus,^{1,2,3} John Kim,^{1,2,4} Catherine A. Foss,⁶ Charles A. Peloquin,⁷ Dima A. Hammoud,⁸ Alvaro A. Ordonez,^{1,2,3} Carlos A. Pardo,^{5,9} and Sanjay K. Jain^{1,2,3,6}

¹Center for Infection and Inflammation Imaging Research, ²Center for Tuberculosis Research, ³Department of Pediatrics, ⁴Department of Anesthesiology and Critical Care Medicine, ⁵Department of Neurology, and ⁵Russell H. Morgan Department of Radiology and Radiological Sciences, Johns Hopkins University School of Medicine, Baltimore, Maryland, USA. ⁵Infectious Disease Pharmacokinetics Laboratory, Pharmacotherapy and Translational Research, University of Florida College of Pharmacy, Gainesville, Florida, USA. ⁵Center for Infectious Disease Imaging, Radiology and Imaging Sciences, NIH, Bethesda, Maryland, USA. ⁵Department of Pathology, Johns Hopkins University School of Medicine, Baltimore, Maryland, USA.

Tuberculous meningitis (TB meningitis) is the most severe form of tuberculosis (TB), requiring 12 months of multidrug treatment for cure, and is associated with high morbidity and mortality. High-dose rifampin (35 mg/kg/d) is safe and improves the bactericidal activity of the standard-dose (10 mg/kg/d) rifampin-containing TB regimen in pulmonary TB. However, there are conflicting clinical data regarding its benefit for TB meningitis, where outcomes may also be associated with intracerebral inflammation. We conducted cross-species studies in mice and rabbits, demonstrating that an intensified high-dose rifampin-containing regimen has significantly improved bactericidal activity for TB meningitis over the first-line, standard-dose rifampin regimen, without an increase in intracerebral inflammation. Positron emission tomography in live animals demonstrated spatially compartmentalized, lesion-specific pathology, with postmortem analyses showing discordant brain tissue and cerebrospinal fluid rifampin levels and inflammatory markers. Longitudinal multimodal imaging in the same cohort of animals during TB treatment as well as imaging studies in two cohorts of TB patients demonstrated that spatiotemporal changes in localized blood-brain barrier disruption in TB meningitis are an important driver of rifampin brain exposure. These data provide unique insights into the mechanisms underlying high-dose rifampin in TB meningitis with important implications for developing new antibiotic treatments for infections.

Introduction

Tuberculous meningitis (TB meningitis) is the most devastating form of tuberculosis (TB), especially among HIV-infected individuals and young children (1–3). Despite the knowledge that key antimicrobials do not penetrate into the brain adequately and that immunopathology is the critical pathologic process, current treatments for TB meningitis are not optimized and continue to be based on those used for pulmonary TB (2).

Rifampin, an inhibitor of DNA-dependent RNA polymerase, has potent, dose-dependent activity against *Mycobacterium tuber-culosis*, with the area under the time-concentration curve (AUC) being the most predictive of bactericidal activity (4–7). Higher rifampin doses could be a promising approach to shortening TB treatment (8–11), with doses up to 35 mg/kg/d demonstrated to be safe in adults with pulmonary TB (8, 12) and children with

Authorship note: CARB, FM, and EWT contributed equally to this work.

Conflict of interest: The authors have declared that no conflict of interest exists.

Copyright: © 2022, Ruiz-Bedoya et al. This is an open access article published under the terms of the Creative Commons Attribution 4.0 International License.

Submitted: October 14, 2021; Accepted: January 26, 2022; Published: March 15, 2022.

https://doi.org/10.1172/JCI155851.

Reference information: J Clin Invest. 2022;132(6):e155851.

many forms of TB (13). Unfortunately, rifampin has limited penetration into the CNS with current regimens and decreases rapidly after treatment initiation (12, 14), leaving room for advances in dose optimization for improved delivery. Moreover, clinical trials in patients with TB meningitis have demonstrated conflicting results, with intravenous administration of high-dose rifampin (13 mg/kg/d) during the first 2 weeks substantially lowering mortality (35% versus 65% in controls) in one study, though a subsequent larger randomized trial utilizing oral rifampin (15 mg/kg/d) did not support this benefit (13, 15). While differences in rifampin exposures in the two trials could explain these differences, it has also been hypothesized that outcomes in TB meningitis may be more strongly associated with changes in intracerebral inflammation rather than bacterial killing. This is relevant, as intensified TB regimens with enhanced bacterial killing could worsen intracerebral inflammation due to the release of proinflammatory components during bacterial lysis. Therefore, the role of high-dose rifampin in improving treatments for TB meningitis remains unknown.

Unlike in pulmonary TB, animal models have not been widely utilized to evaluate new TB drugs and regimens for TB meningitis prior to testing in clinical trials (2), which are not only expensive, but can take several years. Additionally, due to the difficulties and risks of sampling brain tissues, we currently have limited information

regarding antimicrobial drug concentrations and intracerebral inflammation at infection sites (where the pathogen resides). Here, we performed cross-species studies to answer key questions regarding the use of high-dose rifampin for TB meningitis (Figure 1). We performed cross-species studies to evaluate a high-dose (35 mg/kg/d) rifampin-containing regimen in what we believe to be a newly developed mouse model and an established rabbit model (16) of TB meningitis. Advanced PET/CT imaging was utilized for noninvasive, longitudinal monitoring of lesion-specific, intracerebral inflammation during TB treatment. 124I-DPA-713, a ligand for the translocator protein, was utilized as an imaging biomarker of activated microglia and macrophages in mice, providing a noninvasive readout of neuroinflammation (17-19). Multimodal imaging in the same cohort of animals was utilized to explore the mechanisms underlying the spatiotemporal changes in lesionspecific, rifampin brain exposures (11C-rifampin PET/CT) (10, 12) and localized blood-brain barrier disruptions (18F-py-albumin PET/CT). Postmortem analyses to assess detailed vascular pathology (in whole clarified brains), tissue and cerebrospinal fluid (CSF) cytokine levels, immunohistochemistry (inflammation, multidrug resistance protein 1 [MDR-1] efflux pump), and drug levels were performed. Finally, longitudinal imaging studies (MRI, 18F-fluorodeoxyglucose [FDG] PET/CT, and 11C-rifampin PET/CT) and brain biopsies from patients with TB meningitis were analyzed to help us understand the spatiotemporal changes during TB treatments and correlated with the findings from the animal studies.

Results

Animal models of TB meningitis recapitulate human disease

C3HeB/FeJ female mice or New Zealand white rabbits were infected using direct intracranial inoculation with M. tuberculosis (Figure 2A). Exudative meningitis led to adhesion of the brain parenchyma to the skull and exudate at the site of injection, with preserved brain morphology (Figure 2B). Similarly to that of patients with TB meningitis, the CSF from the infected mice and rabbits (12) was noted to have significantly higher protein levels (median, 357.6; IQR, 291.1-468.2 mg/dL; P = 0.002) compared with that of healthy controls (Figure 2C). Histopathological analysis of brain tissues from M. tuberculosis-infected mice and rabbits revealed meningitis in combination with necrotizing and nonnecrotizing parenchymal lesions and activated microglia morphology (Figure 2, D-G and I-K, and Supplemental Figure 1; supplemental material available online with this article; https:// doi.org/10.1172/JCI155851DS1). Inflammatory cells were also detected in the choroid plexus, lateral and fourth ventricles, with scattered multinucleated giant cells and foamy macrophages (Supplemental Figure 2). Focal ¹⁸F-FDG uptake at the infection sites in animals was noted on PET/CT imaging (Figure 2, H and L). Similar findings were noted in a patient with TB meningitis who underwent brain biopsy for clinical reasons, demonstrating parenchymal lesions with multinucleated giant cells and CD68+ cells (a marker of microglia/macrophages) (Figure 2, M and N, and Supplemental Figure 3). Focal fluid-attenuated inversion recovery (FLAIR) hyperintensities on MRI (Figure 2O) correlated with high 18F-FDG PET uptake (Figure 2P and Supplemental Figure 4) in patients with TB meningitis.

High-dose rifampin increases bactericidal activity without increased intracerebral inflammation

Cross-species studies to evaluate a high-dose (35 mg/kg/d) rifampin-containing regimen in mice and rabbits with experimentally induced TB meningitis were performed (20, 21).

Mouse studies. Mice with experimentally induced TB meningitis were randomly allocated to receive a high-dose (human equipotent dose of 35 mg/kg/d) or standard-dose (human equipotent dose of 10 mg/kg/d) rifampin-containing TB regimen in combination with isoniazid, pyrazinamide, and dexamethasone (Figure 3A) at human equipotent doses. The high-dose rifampin-containing TB regimen demonstrated significantly higher bactericidal activity in the brain tissues at all time points and as early as 2 weeks after initiation of treatment (P < 0.001) (Figure 3B). At 6 weeks after initiation of treatment, brains of mice treated with the high-versus standard-dose rifampin-containing TB regimen had approximately 10-fold lower bacterial burden. Reductions in bacterial burden were also noted in the spleen of these mice (Supplemental Figure 5A; P = 0.02). At 2 weeks after treatment initiation, weight gain was observed in all animals, with significantly higher weight gain observed in mice treated with the high- versus the standard-dose rifampin regimen (Supplemental Figure 5B; P = 0.02).

Brain rifampin concentrations significantly decreased during TB treatment in both groups (Figure 3C; P = 0.005) and were consistent with our prior data (12). However, brain rifampin concentrations in mice receiving the high- versus standard-dose rifampin regimen were significantly higher at 2 and 6 weeks after initiating TB treatment (Figure 3C; P < 0.001). Rifampin plasma levels were also significantly higher in mice receiving the high- versus standard-dose rifampin regimen (Supplemental Figure 6A), and the rifampin brain/plasma ratios were no different between treatment regimens (Supplemental Figure 6B). Rifampin levels in the CSF were lower than in the brain tissue and undetectable in all mice treated with the standard-dose rifampin regimen, but detectable in 71% of mice treated with high-dose rifampin (Supplemental Figure 6C).

We also assessed intracerebral inflammation associated with the different treatment regimens. No significant differences were noted in microglia density (Iba-1+ staining) (Figure 3, D and E, and Supplemental Figure 7) or cytokine levels of IFN-γ, TNF, MCP-1 (or CCL-2), IL-10, and IL-17 (Figure 3, F-H, and Supplemental Figure 8, A and B) in brain tissue obtained from mice treated with the high- or standard-dose rifampin regimen. IL-6 levels were significantly lower in brain tissues obtained from mice treated with the high-versus standard-dose rifampin regimen 2 weeks after initiation of TB treatment (P = 0.001), but these differences were not evident at 6 weeks (Supplemental Figure 8C). Similarly, no differences were noted in IFN-γ, TNF, MCP-1 (or CCL-2), and IL-6 levels in CSF obtained from mice treated with the high- or standard-dose rifampin regimen (Supplemental Figure 9). Interestingly, cytokine levels were generally much higher in the CSF than in the brain tissues. Additionally, levels of certain cytokines (TNF, MCP-1) decreased substantially in the CSF by 2 weeks of treatment, but this was not evident in the brain tissues. Longitudinal imaging with 124I-DPA-713 PET was also performed to measure lesion-specific, intraparenchymal brain inflammation. While the 124I-DPA-713 PET signal decreased with treatment (19), no differences were noted in mice treated with the high- or standard-dose rifampin regimen (Figure 3, I and J).

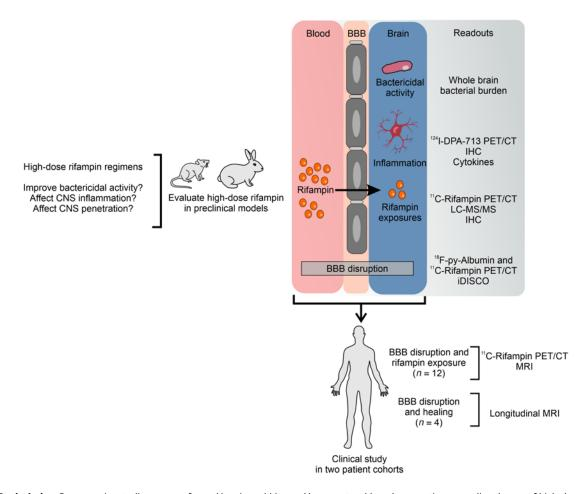

Figure 1. Study design. Cross-species studies were performed in mice, rabbits, and humans to address key questions regarding the use of high-dose rifampin for TB meningitis. Longitudinal, multimodal imaging studies in live animals, supported by postmortem assays, were designed to evaluate the bactericidal activity of high- versus standard-dose rifampin regimens as well as lesion-specific, intracerebral inflammation. Studies to assess intracerebral, lesion-specific rifampin exposures and expression of efflux pumps (e.g., MDR-1) were performed with the goal of identifying pathways that could be modulated to optimize rifampin delivery to the CNS. We also studied the effect of dexamethasone on rifampin levels, intracerebral inflammation, and the efficacy of rifampin-containing regimens. Multimodal imaging in the same cohort of animals was utilized to explore the mechanisms underlying the spatiotemporal changes in lesion-specific, rifampin brain exposures, and localized blood-brain barrier disruptions (18F-py-albumin PET/CT). Postmortem analyses to assess vessel pathology at high resolution were also performed (clarified whole mouse brains – iDISCO protocol). Finally, longitudinal imaging studies in 2 cohorts of patients were analyzed to understand the spatiotemporal changes in rifampin exposures and localized blood-brain barrier disruptions during TB treatment and correlated with the findings from the animal studies. LC-MS/MS, liquid chromatography and tandem mass spectrometry; IHC, immunohistochemistry; BBB, blood-brain barrier.

Rabbit studies. Male and female rabbits with experimentally induced TB meningitis were similarly randomly allocated to receive the high- (human equipotent dose of 35 mg/kg/d) or standard-dose (human equipotent dose of 10 mg/kg/d) rifampin-containing TB regimen in combination with isoniazid, pyrazinamide, and dexamethasone (Figure 4A). Consistent with the data obtained from mice, the high-dose rifampin-containing TB regimen demonstrated significantly higher bactericidal activity (~10fold) in the brain tissues at 2 weeks after initiation of TB treatment (Figure 4B; P = 0.017). As expected, reductions in bacterial burden were also noted in the spleen (Supplemental Figure 10A). Rabbits treated with the high-versus the standard-dose rifampin regimen gained more weight, but these results were not statistically significant (Supplemental Figure 10B). Brain rifampin concentrations in rabbits receiving the high-versus standard-dose rifampin regimen were significantly higher (Figure 4C; P = 0.004). Rifampin levels in the plasma and the CSF were higher in rabbits treated with the high- versus the standard-dose rifampin regimen, though this was not statistically significant (Supplemental Figure 11), but CSF levels were lower than in the brain tissue. Finally, no significant differences were noted in microglia density (Iba-1+ staining) (Figure 4, D and E) in brain tissue obtained from rabbits treated with the high- or standard-dose rifampin regimen, which reproduced the findings in the mouse model.

Dexamethasone affects rifampin exposure, bactericidal activity, and intracerebral inflammation

We studied the effect of dexamethasone, which is the standard of care for the treatment of TB meningitis, on rifampin-containing regimens in mice. Compared with regimens without dexamethasone, the bactericidal activity was lower for dexamethasone-containing standard- and high-dose rifampin regimens (Supplemental Figure 12). Brain rifampin concentration and rifampin brain/plasma ratios were lower in mice receiving regimens with

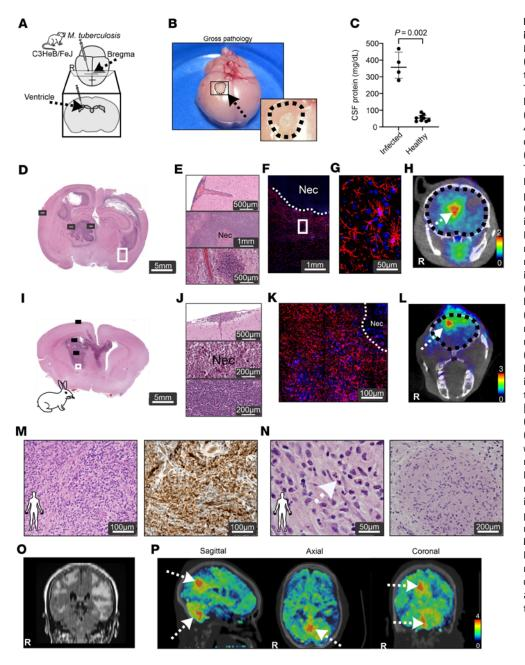

Figure 2. Animal models of TB meningitis recapitulate human disease. Mice (A-H), rabbits (I-L), and humans (M-P). (A) Schematic of brain infection of mice with live M. tuberculosis. Two weeks after infection, brain lesions were noted on gross pathology (B) with high protein in the CSF (n =4-9 animals/group) (C). Histopathology from the brains of infected mice (D-G) and rabbits (I-K) demonstrates TB lesions with inflammatory cells. Panels E and J show meningitis (upper panels), necrotizing tuberculomas (middle panels), and nonnecrotizing tuberculomas (lower panels). Immunohistochemistry demonstrates microglia (Iba-1 stain in red and DAPI nuclear stain in blue) in brains from infected mice (F and G) and rabbits (K). 18F-FDG uptake is noted in the brain lesions on PET/CT images (arrows) from infected mice (H) and rabbits (L). Areas of nonspecific PET uptake were also noted extracranially. (M and N) Histology from brain lesion biopsies from 2 patients with TB meningitis (subjects 3 and 5, Supplemental Table 1) CD68+ cells (right, panel [M]) and multinucleated giant cells (left panel [N], white arrow). (0) MRI from a 67-year-old female with TB meningitis (subject 3, Supplemental Table 1) demonstrating focal FLAIR hyperintensities and ¹⁸F-FDG uptake (arrows) noted on PET/CT images (P). Coronal PET images are presented as standardized uptake values (SUV). High-power views (D, E, I, J, M, and N) are shown in Supplemental Figures 1 and 3, respectively. Data are represented as median ± IQR. Statistical comparisons were performed using a 2-tailed Mann-Whitney-Wilcoxon test (B). R, right; Nec, necrotizing.

dexamethasone (Supplemental Figure 12, C and D; P=0.024). However, intracerebral inflammation measured by ¹²⁴I-DPA-713 PET was also lower in mice receiving dexamethasone compared with those who were not (Supplemental Figure 12E; P=0.006). Similarly, brain-tissue IFN- γ and IL-6 levels were lower in mice receiving dexamethasone (Supplemental Figure 12, F–K; P<0.001 at 2 weeks [IFN- γ and IL-6] and P<0.044 at 6 weeks [IFN- γ]).

Localized blood-brain barrier disruption is an important driver of rifampin brain exposure

Animal studies. Rifampin has limited penetration into the CNS, which also decreases rapidly as early as 2 weeks after treatment initiation (12, 22). Therefore, we performed studies to explore the mechanisms underlying the spatiotemporal changes in rifampin brain exposures with the goal of identifying mechanisms that could

be modulated to optimize rifampin delivery to the CNS. Immunostaining of clarified whole mouse brains with experimentally induced TB meningitis was performed to visualize in 3D, blood vessel pathology at high resolution (1 µm). These studies demonstrated vascular pathology consistent with interrupted blood supply (Figure 5, A and B, and Supplemental Figure 13) associated with localized areas of increased microglia density in TB lesions (Figure 5C and Supplemental Video 1). We also tested to determine whether changes in localized blood-brain barrier disruption could be driving the changes in rifampin brain exposure. Studies with ¹⁸F-py-Albumin, an imaging biomarker of blood-brain barrier disruption (23) (Supplemental Figure 14), and dynamic ¹¹C-rifampin PET acquisitions were performed sequentially in the same set of mice. Dynamic imaging allowed measurements of time-concentration profiles rather than the single time-point measurements

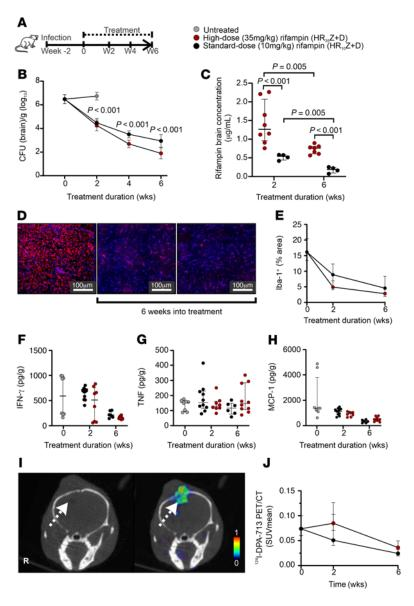

Figure 3. Treatment with a high-dose rifampin-containing regimen in mice. (A) Experimental schematic for multidrug treatment in mice with experimentally induced TB meningitis. Week -2 represents 2 weeks prior to initiation of TB treatments. (B) Bacterial burden (CFU per gram of brain tissue $[log_{10}]$) (n = 9-16 animals/group per time point). (C) Rifampin brain concentration (μ g/mL) (n = 4-8 animals/group). (D) Representative images from untreated (left panel) animals or animals treated with 6 weeks of high-dose (middle panel) or standard-dose (right panel) rifampin-containing regimen demonstrating microglia (Iba-1 stain in red and DAPI nuclear stain in blue) density in brain tissues. (E) Quantification of Iba-1 signal (n = 3 animals/group per time point). (F-H) Brain tissue levels of IFN- γ (F), TNF (G), and MCP-1 (H) (n = 3-6 animals/group per time point, with 2 technical replicates per animal). (I) $^{\rm 124}I$ -DPA-713 PET/CT images from a representative mouse demonstrating a hypodense lesion (left, white arrow) on CT corresponding to ¹²⁴I-DPA-713 PET activity (right, white arrow) at the site of a TB lesion. (j) Serial 124 I-DPA-713 PET imaging presented as SUV_{mean} (n = 5-19 animals/group per time point). Data are represented as median ± IQR range except bacterial burden (CFU), which is presented as mean ± SD. Statistical comparisons were performed using 2-way ANOVA followed by Bonferroni's multiple-comparison test (B and C).

possible with direct tissue measurements in postmortem tissue samples. Spatially compartmentalized ¹¹C-rifampin brain exposures (Figure 5D) were noted to colocalize with the ¹⁸F-py-albumin PET signal (Figure 5E). Both ¹¹C-rifampin exposures (Figure

5F) and the ¹⁸F-py-albumin PET signals (Figure 5G and Supplemental Figure 14E) decreased significantly by 2 weeks after initiation of TB treatment (P < 0.03). Additionally, there was a significant correlation between the lesion-specific ¹⁸F-py-albumin PET uptake and ¹¹C-rifampin exposures (Figure 5H; r = 0.785, P = 0.027). Finally, we evaluated the expression of MDR-1, a P-glycoprotein efflux pump, which can decrease CNS rifampin levels (24). While TB treatment (with rifampin-based regimens) increased MDR-1 expression, there was no significant difference in brain tissues obtained from mice treated with the high- or standard-dose rifampin regimen (Supplemental Figure 15).

Imaging studies in patients with TB meningitis. Imaging studies in 2 cohorts of patients with TB meningitis were used to validate the animal data regarding spatiotemporal changes in rifampin exposures. Brain rifampin exposures in 12 newly identified patients with TB enrolled through a first-in-human study utilizing dynamic ¹¹C-rifampin PET (10, 12) were analyzed. Consistent with the animal data, rifampin brain exposures were significantly higher in a patient with TB meningitis versus patients with pulmonary TB (n = 11), but without meningitis (Figure 6, A and B; P < 0.001). Additionally, and also consistent with the animal data, ¹¹C-rifampin brain exposures were significantly higher in regions with vasogenic edema noted on MRI (vascular leak at the site of TB lesions) versus regions without edema (Figure 6, A and B; *P* < 0.001).

Medical records at the Johns Hopkins Hospitals were queried to identify patients with confirmed TB meningitis who also underwent serial MRI during TB treatment (Figure 6, C-E, and Supplemental Figure 16, and Supplemental Table 1). Blood-brain barrier disruption was estimated using volumetric measurements (cm3) of enhancing brain tissues on postcontrast T1-weighted scans (sites of leakage of gadolinium-based contrast agents [GBCA]), demonstrating a significant decrease at 3 to 5 months after initiation of TB treatment (Figure 6D; P < 0.001; Supplemental Figure 18). Apparent diffusion coefficient (ADC), which is an indirect measure of brain edema in this setting, also demonstrated a significant decrease in all patients at 3 to 5 months after initiation of TB treatment (P = 0.002) (Figure 6E and Supplemental Figure 18). One patient (subject 3, Supplemental Table 1) developed paradoxical worsening (new brain lesion) after initiation of TB treatment, which resolved with continued treatment (Supplemental Figure 17).

Discussion

Animal models have played an essential role in drug development for infectious diseases, especially TB (25). However, unlike with pulmonary TB, animal models

have not been widely utilized to evaluate new TB drugs for TB meningitis (2). To date, several mouse strains have been used to recapitulate TB meningitis (2, 26–28), but these suffer from variability. Here, we describe a tractable murine model of TB meningitis in

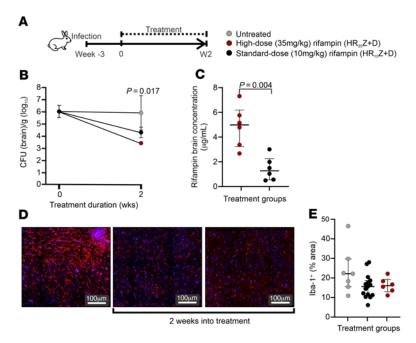

Figure 4. Treatment with a high-dose rifampin-containing regimen in rabbits. (A) Experimental schematic for multidrug treatment in New Zealand white rabbits with experimentally induced TB meningitis. Week -3 represents 3 weeks prior to initiation of TB treatments. (B) Bacterial burden (CFU per gram of brain tissue $\lfloor \log_{10} \rfloor$) (n = 3-4 animals/group per time point). (C) Rifampin brain concentration (μ g/mL) (n = 3-4 animals/group with 1–2 samples/animal). (D) Representative images from untreated (left panel) rabbits or rabbits treated with 2 weeks of high-dose (middle panel) or standard-dose (right panel) rifampin-containing regimen demonstrating microglia (lba-1 stain in red and DAPI nuclear stain in blue) density in brain tissues. (E) Quantification of lba-1 signal (n = 1 animal/group). Data are represented as median \pm IQR except for bacterial burden (CFU), which is presented as mean \pm SD. Statistical comparisons were performed using 2-way ANOVA followed by Bonferroni's multiple-comparison test (B) and 2-tailed Mann-Whitney-Wilcoxon test (C).

C3HeB/FeJ mice using direct intraventricular inoculation, which mimics key features of TB meningitis in humans.

Cross-species studies were performed to evaluate a highdose (35 mg/kg/d) rifampin-containing regimen in mice and rabbits with experimentally induced TB meningitis demonstrating that high-dose rifampin leads to faster bacterial killing as early as 2 weeks after treatment initiation, which is likely due to the observed increased drug exposure in the brain. While all drugs were administered orally for the duration of the TB treatments in both mice and rabbits, rifampin levels were obtained at 30 minutes after an intravenous dose in rabbits and 4 hours after an oral dose in mice corresponding to the time to reach plasma $C_{\rm max}(T_{\rm max})$ in both species. Therefore, higher rifampin levels were noted in rabbits versus mice. Importantly, these rifampin levels are consistent with studies evaluating CSF rifampin levels in adults (29) and children (30) with TB meningitis.

It has been hypothesized that outcomes in TB meningitis may be more strongly associated with changes in intracerebral inflammation rather than bacterial killing (15, 31). This is relevant, as intensified TB regimens with enhanced bacterial killing could worsen intracerebral inflammation due to the release of proinflammatory components during bacterial lysis (32). However, rifampin has been shown to release fewer bacterial proinflammatory

products than other antibiotics (e.g., β-lactams) (31, 32), and one study demonstrated that it also reduces early mortality in experimental Streptococcus pneumoniae meningitis in mice (33), although there may be differences in pathogenesis of meningitis due to S. pneumoniae and M. tuberculosis. CT and 18F-FDG PET are being increasingly used to monitor TB treatment. However, both technologies lack specificity for TBassociated inflammation. Here, noninvasive imaging was utilized to serially monitor the same cohort of mice using 124I-DPA-713 PET, a clinically translatable imaging biomarker for TB-associated inflammation (specific for activated microglia/macrophages) (16-19), which demonstrated no differences in lesionspecific, intraparenchymal brain inflammation in animalstreated with either high-orstandard-doser if ampincontaining regimen. Postmortem analyses of brain tissues and CSF were consistent with the imaging data. Additionally, cytokine levels in the CSF of mice declined with TB treatment, which is consistent with the trends noted in cytokine levels in lumbar and ventricular CSF obtained from patients with TB meningitis (34, 35). Overall, the cytokine levels in the CSF did not correlate with those noted in the brain tissues. Similarly, rifampin levels in the CSF were also discordant with those in the brain parenchyma and consistent with our prior findings (12), reinforcing that drug concentrations, inflammation, and likely bacterial burden are spatially compartmentalized. This is an important finding, as CSF studies are commonly utilized in many clinical trials, but CSF may not be an adequate surrogate of disease in TB meningitis. Due to the limited availability of species-specific reagents, cytokine analyses were not feasible in rabbit tissues. However, con-

sistent with the mouse data, no significant differences were noted in microglia density in brain tissues obtained from rabbits treated with the high- or standard-dose rifampin regimen.

Dexamethasone is included in the standard of care for the treatment of patients with TB meningitis (36, 37). However, the benefit of steroids in HIV-positive patients with TB meningitis remains unclear. Additionally, genetic polymorphisms that modulate inflammatory responses in the host, e.g., leukotriene A4 hydrolase expression (LTA4H), tryptophan metabolism (36), may affect mortality in patients with TB meningitis. For example, TT homozygotes, with increased expression of LTA4H, had the highest survival benefit when treated with dexamethasone in a Vietnamese cohort, although this was not observed in an Indonesian cohort (37). Indeed, steroids may only confer a modest survival benefit in studies, likely secondary to the absence of the T allele in the vast majority of people worldwide (37). Conversely, dexamethasone is associated with a number of adverse events (38, 39) and has drug-drug interactions with rifampin (40). Here, we demonstrate that adjunctive use of dexamethasone in mice with experimentally induced TB meningitis results in lower bactericidal activity. This was associated with reduced intraparenchymal rifampin levels, likely due to healing of the blood-brain barrier disruption by corticosteroids. Nevertheless,

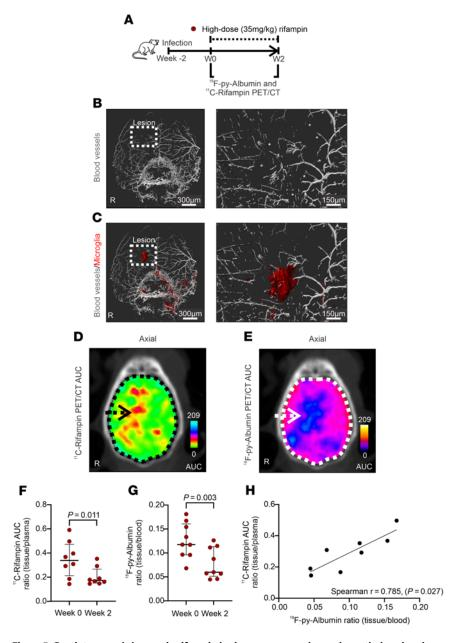

Figure 5. Spatiotemporal changes in rifampin brain exposures and vascular pathology in mice. (**A**) Experimental schematic. Whole brain immunostaining (iDISCO) was performed to visualize arteries (**B**, α-SMA stain in white) and microglia (**C**, lba-1 in red) in infected mice. Truncated arteries are marked with asterisks. (**D**) "C-Rifampin PET AUC shown as a heatmap overlaid on the axial CT section. (**E**) Corresponding ¹⁸F-py-Albumin PET AUC heatmap. Arrows point to the lesion, while the dotted line outlines the brain parenchyma. (**F**) "C-Rifampin brain/plasma AUC ratios (n = 4 animals per time point). (**G**) ¹⁸F-py-Albumin brain/plasma ratio (n = 9 animals per time point). (**H**) Correlation between the lesion-specific ¹⁸F-py-Albumin PET uptake and "C-rifampin exposures. Data are represented as median ± IQR. Statistical comparisons were performed using 2-tailed Mann-Whitney-Wilcoxon test (**F** and **G**) and Spearman's rank correlation (**H**).

the beneficial antiinflammatory effects of dexamethasone were shown in the brain by the reduction of inflammation biomarkers (e.g., IFN- γ and IL-6). While identified originally as a B cell differentiation factor, IL-6 plays a key role in the physiological homeostasis and pathogenesis of neuroinflammation (41). Interestingly, dexamethasone does not alter the CSF proinflammatory cytokines or chemokines in patients with TB meningitis (38),

further highlighting that disease pathology in TB meningitis is compartmentalized.

The CNS is separated from the systemic circulation by the blood-brain barrier and the blood-CSF barrier (together often referred to as the blood-brain barrier), which limit penetration of exogenous substances into the brain parenchyma and the CSF compartments, respectively. Additionally, the presence of cerebral stroke, vasculitis, and vasospasm increases the risk of brain hypoxia and drive host immune response (42-44). Whole-brain immunostaining of clarified mouse brains with experimentally induced TB meningitis demonstrated arterial damage and inflammation at the site of TB lesions. Multimodal imaging in animals revealed spatially compartmentalized brain rifampin exposures with increased exposures in regions with bloodbrain barrier disruption. Consistent with the animal data, brain rifampin exposures in patients imaged with dynamic 11C-rifampin PET/CT (10, 12, 30, 45) were spatially compartmentalized with substantially higher rifampin exposures in regions with vascular leak and brain edema. We have previously demonstrated significant decreases in rifampin brain exposures in the rabbit model using ¹¹C-rifampin PET/CT as early as 2 weeks after initiation of TB treatment (12). The data from the mouse model not only corroborate these results, but also provided a possible mechanistic explanation by demonstrating decreased blood-brain barrier disruption at 2 weeks of treatment as well. The second cohort of 4 patients with TB meningitis demonstrated a significant (P < 0.001) decrease in the lesion-specific blood-brain barrier disruptions at 3 to 5 months after initiation of TB treatment, confirming the blood-brain barrier healing seen in the mouse model. Finally, while TB treatment (with rifampin-based regimens) modestly increased MDR-1 expression, there was no significant difference in MDR-1 expression in brain tissues obtained from mice treated with the high- or standard-dose rifampin regimen. However, additional studies are needed to assess the role of MDR-1 (or other mechanisms), which could be modulated to enhance rifampin exposure in the CNS.

Our studies have some limitations. While treatment for TB meningitis is for 12 months, we performed studies at early time points (up to 6 weeks). This is because most deaths (and neurological damage) in TB meningitis occur early (13, 45), with one study reporting the majority of deaths within 2 weeks of hospital admission (43, 46), highlighting the need for early interventions for TB meningitis (47). The animal models utilized in this study used

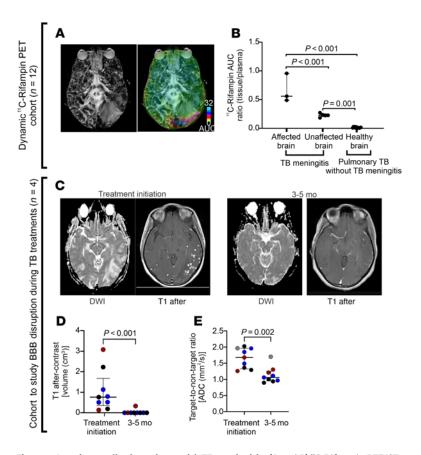

Figure 6. Imaging studies in patients with TB meningitis. (A and B) ¹¹C-Rifampin PET/CT to study rifampin exposures. (A) MRI T2 FLAIR maximum intensity projection (MIP) (right) with the corresponding ¹¹C-rifampin PET AUC overlaid as a heatmap (left). (B) ¹¹C-Rifampin brain/plasma AUC ratios in brain regions with and without vasogenic edema in a patient with TB meningitis (n = 1 patient with 7 VOI) and in brains of patients with pulmonary TB, but without meningitis (n = 11 patients, 1 VOI per patient). (**C-E**) Another cohort of patients with TB meningitis who underwent serial MRI during TB treatment was used to assess the blood-brain barrier disruption (n = 4 patients). (C) Representative MRI axial sections with DWI and T1 after contrast at treatment initiation (left) and after 3 months of treatment (subject 1, Supplemental Table 1). (D) Changes in brain T1 after contrast volume (cm³) during TB treatment (n = 3; no contrast was administered for subject 4 with chronic renal disease). (E) Changes in brain diffusion (ADC [mm²/s]) for all 4 patients. All patients received 2 months of initiation treatment with HRZ with or without fluoroquinolones, followed by continuation phase with at least 12 months of HR treatment. Panel C and the corresponding T2 FLAIR are shown in Supplemental Figure 18A. Data are represented as median ± IQR. Statistical comparisons were performed using 2-way ANOVA followed by Bonferroni's multiple-comparison test (B) and 2-tailed Mann-Whitney-Wilcoxon test (D and E). TB drug treatments are abbreviated. BBB, blood-brain barrier; T1 post, T1 after contrast image.

direct intracranial inoculation with *M. tuberculosis*, which, while not the natural route of infection (47), recapitulated key pathological features of human TB meningitis. While both male and female rabbits were utilized in the current studies, only female mice were utilized and additional studies with both male and female mice are required to understand sex differences in TB meningitis. Additionally, collection of CSF in mice remains technically challenging, and therefore analyses were limited to a single time point (2 weeks) after initiation of TB treatment. Although we provide biological surrogates for efficacy (bactericidal activity and neuroinflammation), we plan to include additional clinical readouts (e.g., time to death) in future studies. Microdoses (nanograms to micrograms) of ¹¹C-rifampin were administered per subject for the

PET studies (48). Direct measures of rifampin tissue levels were performed at least 2 weeks after initiation of a rifampin-based TB treatment in animals when autoinduction of hepatic metabolism had peaked (1, 10). Similarly, all TB patients undergoing "C-rifampin PET had received at least 10 days of a rifampin-based regimen at the time of the studies (10). While "C-rifampin PET data on brain penetration was obtained from all the TB patients, only one patient had TB meningitis. Finally, despite the lack of temporal sequential "C-rifampin PET, the MRI data in patients with TB meningitis support that blood-brain barrier disruption is lesion specific and that this disruption in the blood-brain barrier function significantly (*P* < 0.001) decreases after initiation of TB treatment.

Clinical trials are expensive and can take many years to complete, especially for TB meningitis, which is a less common form of TB. Additionally, patients in different disease stages (early and advanced) are enrolled in the same clinical trials, which has become an important confounder for evaluating new treatments (2). Our data suggest that animal models of TB meningitis can be used to evaluate and prioritize promising treatments prior to their evaluation in clinical trials. State-of-the-art, clinically translatable imaging approaches can also expedite unbiased, crossspecies studies and validation of animal data in relevant human populations (10, 49, 50). Finally, while rifampin is a key first-line TB drug, it is widely used to treat serious infections due to other pathogens, e.g., Staphylococcus aureus (and methicillin-resistant S. aureus [MRSA]) (51). Therefore, our studies are broadly applicable to other infections and could enable personalized medicine in resource-rich settings.

Methods

Animal studies. Female C3HeB/FeJ mice (7 to 8 weeks old, Jackson Laboratories) were infected through a burr hole (Micro-Drill Kit, Braintree Scientific Inc.) using a stereotaxic instrument (David KOPF Instruments, model 900) at specified coordinates (0.6 mm dorsal to bregma, 1.2 mm lateral to middle line, and 2 mm ventral) for intraventricular injection. Titrated frozen stocks were used to implant 6.41 ± 0.08 log₁₀ CFU of *M. tuberculosis* H37Rv in

 $2.7~\mu L$ or PBS using a 5 μL Hamilton syringe (Hamilton, 88000). CSF was obtained from mice using a published protocol (52) modified for use in an animal biosafety level-3 (ABSL-3) facility. Protein levels were measured using a BCA Protein Assay Kit (Thermo Fisher). Titrated frozen stocks were used to implant $5.57 \pm 1.09 \log_{10}$ CFU in male and female New Zealand white rabbits (5 to 6 days old, Robinson Services Inc.), as described previously (16), but modified for intraventricular injection. Based on human equivalent neurodevelopment at the time of infection, the mouse and rabbit models represent adult and pediatric (6 to 12 months old) age groups, respectively (20, 53). Treatments began 2 and 3 weeks after infection in mice and rabbits, respectively.

Experimentally infected mice and rabbits were randomly allocated to receive standard-dose (10 mg/kg/d) or high-dose (35 mg/kg/d)

rifampin (R₁₀ and R₃₅, respectively) in combination with isoniazid, pyrazinamide, and dexamethasone by oral gavage (except that dexamethasone was administered intraperitoneally in mice) 5 days per week at human equipotent doses (Supplemental Table 2) (54, 55). Dexamethasone dose was based on the already known biological effect in mice (56, 57) and dosing conversion between mice and humans (55) as well as rabbits and humans (54). In mice, rifampin dose prior to sample collection for mass spectrometry was administered by oral gavage and tissue harvested at the time to reach plasma $C_{max}(T_{max})$ (58). However, due to the unique digestive physiology in rabbits, on the day of sacrifice, rifampin was administered intravenously with sample collection performed 30 minutes after the dose, consistent with our previous studies (10, 12). Quantification of bacterial burden in whole-brain and spleen tissues was performed as described previously (10). Multiplex Luminex assays (EMD Millipore) were performed to measure cytokine levels and normalized to protein. Evans blue extravasation assays were performed in M. tuberculosis-infected and control (PBS injected) animals injected intravenously with 5 mL/kg of 2% (w/v) Evans blue. One hour after injection, animals were sacrificed and perfused with PBS through the heart (left ventricle). Evans blue was visualized and quantified by optical imaging (excitation at 620 nm, emission at 680 nm) using the IVIS Lumina LT (PerkinElmer).

Tissues were incubated overnight at 4°C with primary antibodies targeting Iba-1 (Wako, 019-19741, 1:500) and P-glycoprotein (Novus Biological, catalog 1007906, 1:100) for mice and Iba-1 (Abcam, catalog ab107159, 1:500) for rabbit tissues. Secondary goat (Thermo Fisher, catalog A11011) or donkey (Thermo Fisher, catalog A32849) Alexa Fluor antibodies were utilized and imaged with an Nikon A1+ confocal microscope. Data analyses were performed using HALO (Indica Labs). To decrease bias, regions of interest were drawn at the edge of TB lesions to quantify immunofluorescence in predefined zones A (<500 μ m), B (>500 μ m to <1,000 μ m), and C (>1,000 μ m); measurements indicate distance from border of the lesion (Supplemental Figure 7). All zones had the same area (0.26 mm²). Immunostaining of clarified whole mouse brains was performed to visualize pathology in 3D using the iDISCO protocol (59). Vasculature and microglia were labeled by targeting α -SMA (Abcam, 1000093) and Iba-1 (Wako, 1037485), respectively. Whole brains were imaged with light sheet microscopy (LaVision BioTec UltraMicroscope II) and visualized and quantified using Imaris (version 9.2). Same-size volumes of interest (VOIs) were created on the lesion and contralateral areas. Quantification of α -SMA intensity was represented as percentage of area.

Plasma, CSF, and brain tissues were assayed using validated ultra-high-performance liquid chromatography (UPLC) and liquid chromatography-tandem mass spectrometry (LC-MS/MS) for rifampin at the Infectious Diseases Pharmacokinetics Laboratory of the University of Florida (standard curves from 50.00 to 0.05 $\mu g/mL$). The assays measured both the free and protein-bound rifampin. Calibration curves were prepared in plasma and in artificial CSF, and assay performance was similar in both. The 25-desacetyl rifampin was not measured in mice and was undetectable in rabbit CSF and brain tissues.

Human studies. Studies were performed in 2 cohorts of TB patients. The first cohort comprised 12 TB patients enrolled from January 2017 to February 2019 in a first-in-human study utilizing dynamic ¹¹C-rifampin PET/CT (10) at the Johns Hopkins Hospitals. All patients received at least 10 days of TB treatment by the time of imaging. The second cohort of 4 patients with TB meningitis was established by

retrospective analysis of medical records at the Johns Hopkins Hospitals from July 2011 to July 2021 to identify patients with confirmed drug-susceptible (microbiology or molecular methods) TB meningitis who underwent longitudinal MRI assessments during TB treatment. Blood-brain barrier disruption was estimated using volumetric measurements (cm³) of enhancing brain tissues on postcontrast T1-weighted scans (sites of leakage of GBCA). ADC, which measures the diffusion magnitude of water molecules in tissues, was used as an indirect measure of brain edema. Brain tissue biopsies (performed for clinical reasons) were utilized for histopathological analysis.

Imaging. ¹¹C-Rifampin was synthesized at the Johns Hopkins PET Center using current good manufacturing practices. ¹²⁴I-DPA-713 and ¹⁸F-py-albumin (methods adapted from refs. 60, 61) were synthesized for animal use. ¹⁸F-FDG was purchased from Sofie Co.

Live M. tuberculosis-infected animals were imaged inside transparent and sealed biocontainment cells compliant with BSL-3 containment and capable of delivering air-anesthetic mixture to sustain live animals during imaging, as previously described (19). PET/CT acquisition was performed on the nanoScan PET/CT (Mediso) after intravenous injection of the radiotracer as follows: 15 minutes static PET 45 minutes after injection of ¹⁸F-FDG (5.8 ± 0.3 MBq) after fasting for at least 8 hours; 20 minutes static PET 24 hours after injection of $^{124}\mbox{I-DPA-713}$ (8.6 \pm 0.5 MBq); and dynamic PET for 40 minutes immediately after injection of ¹¹C-rifampin (8.9 ± 5.1 MBq) or ¹⁸F-py-albumin (6.2 ± 0.4 MBq). In animals undergoing multimodal imaging, radiotracer injection was separated by 1 day and performed sequentially using from short to long half-life radiotracers (i.e., 11C first, 18F, and finally 124I) to avoid contamination from residual radiotracer. Images were reconstructed and coregistered using VivoQuant, version 3.5 (InviCRO), and spherical VOIs were drawn to measure PET activity or time-activity curves in the blood (left ventricle), brain lesions, and contralateral unaffected regions. Whole blood VOIs were corrected to plasma using the average hematocrit (45%) in mice. Heatmap overlays were implemented using RStudio Version 1.2.1335 (R Foundation).

Human studies were conducted as previously reported (10, 12). Briefly, a dynamic PET/CT (Biograph mCT, Siemens) was performed for 45 minutes (midabdomen to the skull vertex) immediately after an intravenous injection of ¹¹C-rifampin (337 ± 14 MBq). Images were reconstructed and coregistered using PMOD (PMOD Technologies LLC). 3D spherical VOIs were drawn to measure 11C-rifampin in the blood (left ventricle), brain lesions (visualized with T1 postcontrast and T2 FLAIR MRI sequences), and contralateral unaffected brain regions. Whole blood VOIs were corrected to plasma using the patient hematocrit. PET/CT was performed after intravenous injection of ¹⁸F-FDG (310-318 MBq) on a Discovery DRX PET/CT scanner (GE Healthcare) or Biograph mCT PET/CT. The "hot contour ROI" PMOD tool was used to measure lesion volumes in T1 after contrast within the high-intensity areas. 3D spherical VOIs of the same size were drawn to measure the ADC on diffusion-weighted imaging (DWI). Due to the logistics of scanning patients, some MRI scans were acquired on different scanners. This does not affect quantification of T1 postcontrast enhancement, as volume rather than intensity of enhancing tissues was used for the current studies. Similarly, for ADC quantification, an internal normalization approach was utilized in which ADC values in the relevant involved VOIs were normalized to contralateral VOIs. This ratio-based method eliminates the variability of ADC measures across scanners.

Statistics. Prism 9.2 (GraphPad Software Inc.) was used. Data are represented as median \pm IQR except bacterial burden (CFU), which is presented as mean \pm SD. Multiple comparisons were performed using 2-way repeated-measures ANOVA followed by Bonferroni's multiple-comparison test. Significance between 2 groups was determined with 2-tailed t test (parametric distribution) or Mann-Whitney-Wilcoxon test (nonparametric distribution). Correlation analysis for PET imaging was performed using Spearman's correlation analysis. $P \le 0.05$ was considered statistically significant. Sample size, selection, and replicates are provided in the figure legends. Although animal and human studies were not blinded, a unique identification number was provided to each subject and measurements were made without knowledge of group assignment.

Study approval. All protocols were approved by the Johns Hopkins University Biosafety, Radiation Safety, Animal Care and Use, and IRB committees. The first cohort comprised 12 TB patients in a first-in-human study utilizing dynamic "C-rifampin PET/CT (10, 12) at the Johns Hopkins Hospitals per the US FDA Radioactive Drug Research Committee program guidelines (62, 63). These studies were approved by the Johns Hopkins University IRB Committee and the Maryland Department of Health IRB. Written, informed consent was obtained from all participants, and there was no external data and safety monitoring board. The second cohort of 4 patients with TB meningitis was established by retrospective analysis of medical records at the Johns Hopkins Hospitals. Only deidentified images are presented.

Author contributions

CARB and SKJ conceptualized and designed the studies. CARB, FM, MB, KF, PDJ, and AAO performed the mouse studies. EWT,

CE, MB, KF, and JK performed the rabbit studies. EWT supervised the rabbit studies. CARB, FM, and MB analyzed the animal PET/CT data. FJM, CE, AAO, and CARB performed and analyzed the immunofluorescence data. FJM and CE performed the iDIS-CO studies. CARB and FJM analyzed the iDISCO data. FM and PDJ synthesized ¹⁸F-py-albumin. CAF synthesized ¹²4I-DPA-713. CA Peloquin performed mass spectrometry for rifampin. MIRM and CA Pardo supervised the extraction of data from the cohort to study blood-brain barrier disruption during TB treatment. CARB and AAO analyzed the human PET/CT data. CARB and DAH analyzed the human MRI data. CARB and SKJ collated and analyzed all the data in this manuscript and performed statistical analyses. CARB, FM, EWT, and SKJ wrote the initial draft, and all coauthors edited the manuscript. SKJ obtained funding and supervised the project.

Acknowledgments

This work was funded by NIH R01-AI145435-A1, R01-AI153349, Director's Transformative Research Award R01-EB020539, and R01-HL131829 (to SKJ) and K08-AI139371-A1 (to EWT).

We thank all the study patients. We also want to thank Jeff Leal (Johns Hopkins Hospitals) for curating the human imaging data as well as Marina Rosa and Alex Yamashita (Johns Hopkins Hospitals) for training on the stereotaxic instrument.

Address correspondence to: Sanjay K. Jain, 1550 Orleans Street, Room 1.09, Baltimore, Maryland 21287, USA. Phone: 410.502.8241; Email: sjain5@jhmi.edu.

- 1. Wilkinson RJ, et al. Tuberculous meningitis. *Nat Rev Neurol*. 2017;13(10):581–598.
- Jain SK, et al. Tuberculous meningitis: a roadmap for advancing basic and translational research. *Nat Immunol.* 2018;19(6):521–525.
- Chiang SS, et al. Treatment outcomes of child-hood tuberculous meningitis: a systematic review and meta-analysis. *Lancet Infect Dis*. 2014:14(10):947-957
- Diacon AH, et al. Early bactericidal activity of high-dose rifampin in patients with pulmonary tuberculosis evidenced by positive sputum smears. Antimicrob Agents Chemother. 2007;51(8):2994-2996.
- Chigutsa E, et al. Impact of nonlinear interactions of pharmacokinetics and MICs on sputum bacillary kill rates as a marker of sterilizing effect in tuberculosis. Antimicrob Agents Chemother. 2015;59(1):38-45.
- Pasipanodya JG, et al. Serum drug concentrations predictive of pulmonary tuberculosis outcomes. J Infect Dis. 2013;208(9):1464–1473.
- Swaminathan S, et al. Drug concentration thresholds predictive of therapy failure and death in children with tuberculosis: bread crumb trails in random forests. Clin Infect Dis. 2016;63(suppl 3):S63-S74.
- Boeree MJ, et al. High-dose rifampicin, moxifloxacin, and SQ109 for treating tuberculosis: a multi-arm, multi-stage randomised controlled trial. *Lancet Infect Dis*. 2017;17(1):39–49.

- Garcia-Prats AJ, et al. Pharmacokinetics and safety of high-dose rifampicin in children with TB: the Opti-Rif trial. J Antimicrob Chemother. 2021;76(12):3237-3246.
- Ordonez AA, et al. Dynamic imaging in patients with tuberculosis reveals heterogeneous drug exposures in pulmonary lesions. *Nat Med*. 2020;26(4):529-534.
- Svensson EM, et al. Model-based meta-analysis of rifampicin exposure and mortality in indonesian tuberculous meningitis trials. Clin Infect Dis. 2020;71(8):1817–1823.
- 12. Tucker EW, et al. Noninvasive ¹¹ C-rifampin positron emission tomography reveals drug biodistribution in tuberculous meningitis. *Sci Transl Med.* 2018;10(470):eaau0965.
- Ruslami R, et al. Intensified regimen containing rifampicin and moxifloxacin for tuberculous meningitis: an open-label, randomised controlled phase 2 trial. *Lancet Infect Dis*. 2013;13(1):27-35.
- 14. Heemskerk AD, et al. Intensified antituberculosis therapy in adults with tuberculous meningitis. N Engl J Med. 2016;374(2):124–134.
- Heemskerk AD, et al. Therapy for tuberculous meningitis. N Engl J Med. 2016;374(22):2188–2189.
- Tucker EW, et al. Microglia activation in a pediatric rabbit model of tuberculous meningitis. Dis Model Mech. 2016;9(12):1497-1506.
- 17. Foss CA, et al. Noninvasive molecular imaging of tuberculosis-associated inflammation

- with radioiodinated DPA-713. *J Infect Dis*. 2013;208(12):2067–2074.
- Foss CA, et al. Biodistribution and radiation dosimetry of ¹²⁴ I-iodo-DPA-713, a PET radiotracer for macrophage-associated inflammation. *J Nucl Med.* 2018;59(11):1751–1756.
- Ordonez AA, et al. Radioiodinated DPA-713 imaging correlates with bactericidal activity of tuberculosis treatments in mice. Antimicrob Agents Chemother. 2015;59(1):642-649.
- Semple BD, et al. Pediatric rodent models of traumatic brain injury. Methods Mol Biol. 2016;1462:325-343.
- de Graaf-Peters VB, Hadders-Algra M. Ontogeny of the human central nervous system: what is happening when? *Early Hum Dev*. 2006;82(4):257–266.
- Nau R, et al. Penetration of drugs through the blood-cerebrospinal fluid/blood-brain barrier for treatment of central nervous system infections. Clin Microbiol Rev. 2010;23(4):858–883.
- 23. Bocan TM, et al. Characterization of brain inflammation, apoptosis, hypoxia, blood-brain barrier integrity and metabolism in venezuelan equine encephalitis virus (VEEV TC-83) exposed mice by in vivo positron emission tomography imaging. Viruses. 2019;11(11):E1052.
- Miller DS, et al. Modulation of P-glycoprotein at the blood-brain barrier: opportunities to improve central nervous system pharmacotherapy. *Pharmacol Rev.* 2008;60(2):196-209.

- 25. Nuermberger EL. Preclinical efficacy testing of new drug candidates. *Microbiol Spectr*. 2017;5(3).
- Kapoor N, et al. Nitric oxide is involved in mycobacterium bovis bacillus Calmette-Guérin-activated Jagged1 and Notch1 signaling. *J Immunol*. 2010;184(6):3117–3126.
- van Well GTJ, et al. A new murine model to study the pathogenesis of tuberculous meningitis.
 J Infect Dis. 2007;195(5):694-697.
- Be NA, et al. Murine model to study the invasion and survival of Mycobacterium tuberculosis in the central nervous system. J Infect Dis. 2008;198(10):1520-1528.
- Cresswell FV, et al. High-dose oral and intravenous rifampicin for the treatment of tuberculous meningitis in predominantly human immunodeficiency virus (HIV)-positive Ugandan adults: a phase II open-label randomised controlled trial. Clin Infect Dis. 2021;73(5):876-884.
- Ruslami R, et al. Pharmacokinetics and safety/ tolerability of isoniazid, rifampicin and pyrazinamide in children and adolescents treated for tuberculous meningitis. Arch Dis Child. 2021;107(1):70-77.
- 31. Bottcher T, et al. Rifampin reduces production of reactive oxygen species of cerebrospinal fluid phagocytes and hippocampal neuronal apoptosis in experimental Streptococcus pneumoniae meningitis. J Infect Dis. 2000;181(6):2095–2098.
- 32. Stuertz K, et al. Differential release of lipoteichoic and teichoic acids from Streptococcus pneumoniae as a result of exposure to beta-lactam antibiotics, rifamycins, trovafloxacin, and quinupristin-dalfopristin. *Antimicrob Agents Chemother*. 1998;42(2):277-281.
- Nau R, et al. Rifampin reduces early mortality in experimental Streptococcus pneumoniae meningitis. J Infect Dis. 1999;179(6):1557–1560.
- 34. Donald P, et al. Concentrations of interferon γ, tumor necrosis factor α, and interleukin-1β in the cerebrospinal fluid of children treated for tuberculous meningitis. *Clin Infect Dis.* 1995;21(4):924–929.
- Mastroianni CM, et al. Cerebrospinal fluid cytokines in patients with tuberculous meningitis. Clin Immunol Immunopathol. 1997;84(2):171–176.
- van Laarhoven A, et al. Cerebral tryptophan metabolism and outcome of tuberculous meningitis: an observational cohort study. *Lancet Infect Dis.* 2018;18(5):526–535.
- Whitworth LJ, et al. Elevated cerebrospinal fluid cytokine levels in tuberculous meningitis predict survival in response to dexamethasone. Proc Natl

- Acad Sci USA. 2021;118(10):e2024852118.
- 38. Simmons CP, et al. The clinical benefit of adjunctive dexamethasone in tuberculous meningitis is not associated with measurable attenuation of peripheral or local immune responses. *J Immunol*. 2005;175(1):579–590.
- 39. Stark AR, et al. Adverse effects of early dexamethasone treatment in extremely-low-birthweight infants. National Institute of Child Health and Human Development Neonatal Research Network. N Engl J Med. 2001;344(2):95–101.
- 40. Borcherding SM, et al. Update on rifampin drug interactions. II. *Arch Intern Med.* 1992;152(4):711–716.
- Gruol DL, Nelson TE. Physiological and pathological roles of interleukin-6 in the central nervous system. Mol Neurobiol. 1997;15(3):307–339.
- 42. Rich AR, McCordock HA. The pathogenesis of tuberculous meningitis. *Bull Johns Hopkins Hosp*. 1933:52:5-37.
- 43. Be NA, et al. Pathogenesis of central nervous system tuberculosis. *Curr Mol Med*. 2009;9(2):94–99.
- 44. Ong CWM, et al. Hypoxia increases neutrophil-driven matrix destruction after exposure to Mycobacterium tuberculosis. *Sci Rep.* 2018;8(1):11475.
- Jaipuriar RS, et al. Early mortality among immunocompetent patients of tuberculous meningitis: a prospective study. Am J Trop Med Hyg. 2019;101(2):357–361.
- Soria J, et al. Mortality in hospitalized patients with tuberculous meningitis. BMC Infect Dis. 2019;19(1):9.
- 47. Jain SK, et al. Mycobacterium tuberculosis invasion and traversal across an in vitro human blood-brain barrier as a pathogenic mechanism for central nervous system tuberculosis. J Infect Dis. 2006;193(9):1287-1295.
- 48. Burt T, et al. Phase O/microdosing approaches: time for mainstream application in drug development? Nat Rev Drug Discov. 2020;19(11):801-818.
- Ordonez AA, et al. Visualizing the dynamics of tuberculosis pathology using molecular imaging. *J Clin Invest*. 2021;131(5):145107.
- Ordonez AA, et al. Molecular imaging of bacterial infections: overcoming the barriers to clinical translation. Sci Transl Med. 2019;11(508):eaax8251.
- Gordon O, et al. Dynamic PET-facilitated modeling and high-dose rifampin regimens for Staphylococcus aureus orthopedic implant-associated infections. Sci Transl Med. 2021;13(622):eabl6851.
- 52. Lim NK, et al. An improved method for collection of cerebrospinal fluid from anesthetized mice.

- J Vis Exp. 2018;(133):56774.
- 53. Saadani-Makki F, et al. Intrauterine administration of endotoxin leads to motor deficits in a rabbit model: a link between prenatal infection and cerebral palsy. Am J Obstet Gynecol. 2008;199(6):651.e1-e7.
- 54. Food and Drug Administration. Estimating the Maximum Safe Starting Dose in Initial Clinical Trials for Therapeutics in Adult Healthy Volunteers. https://www.fda.gov/regulatory-information/search-fda-guidance-documents/estimating-maximum-safe-starting-dose-initial-clinical-trials-therapeutics-adult-healthy-volunteers. Accessed January 27, 2022.
- 55. Nair AB, Jacob S. A simple practice guide for dose conversion between animals and human. *J Basic Clin Pharm.* 2016;7(2):27–31.
- 56. Rauchhaus U, et al. Separating therapeutic efficacy from glucocorticoid side-effects in rodent arthritis using novel, liposomal delivery of dexamethasone phosphate: long-term suppression of arthritis facilitates interval treatment. Arthritis Res Ther. 2009;11(6):R190.
- Groenink L, et al. HPA axis dysregulation in mice overexpressing corticotropin releasing hormone. *Biol Psychiatry*. 2002;51(11):875–881.
- Rosenthal IM, et al. Dose-ranging comparison of rifampin and rifapentine in two pathologically distinct murine models of tuberculosis. *Antimi*crob Agents Chemother. 2012;56(8):4331–4340.
- Kirst C, et al. Mapping the fine-scale organization and plasticity of the brain vasculature. *Cell*. 2020;180(4):780-795.
- 60. Basuli F, et al. Facile room temperature synthesis of fluorine-18 labeled fluoronicotinic acid-2,3,5,6-tetrafluorophenyl ester without azeotropic drying of fluorine-18. *Nucl Med Biol.* 2016;43(12):770-772.
- Basuli F, et al. Synthesis of fluorine-18 radio-labeled serum albumins for PET blood pool imaging. Nucl Med Biol. 2015;42(3):219–225.
- 62. Food and Drug Administration. Guidance for Industry and Researchers: The Radioactive Drug Research Committee: Human Research Without An Investigational New Drug Application. https:// www.fda.gov/files/drugs/published/Radioactive-Drug-Research-Committee--Human-Research-Without-An-Investigational-New-Drug-Application.pdf. Accessed January 27, 2022.
- Ordonez AA, et al. Imaging Enterobacterales infections in patients using pathogen-specific positron emission tomography. *Sci Transl Med*. 2021;13(589):eabe9805.